

## Upper Extremity

### Shoulder:

Cor PDFS; FOV 16, 3/0.5

Sagittal PDFS; 14-16; 3/0.5

Sagittal T1; FOV 14-16; 3/0.5

Axial PDFS; FOV 12-14; 3/0.5, 512/256

If arthrogram, add:

Cor T1 Fat Sat

Axial T1 Fat Sat

Axial plane along axis of humeral shaft. Cover top of AC joint to proximal humeral diaphysis.



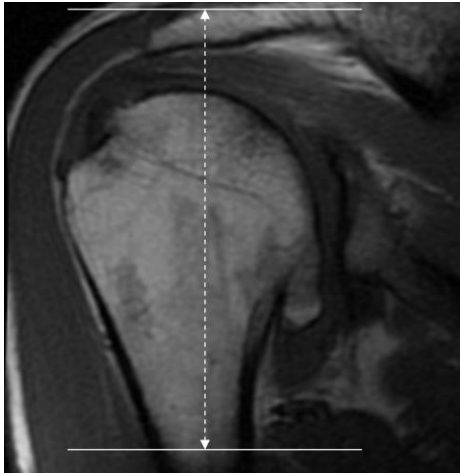

Coronal plane from axials, parallel to the supraspinatus tendon



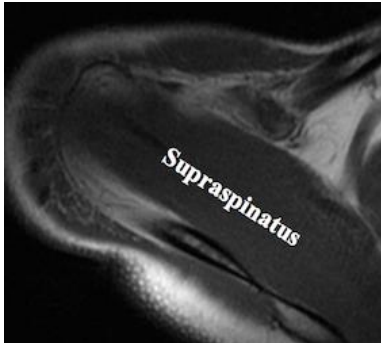

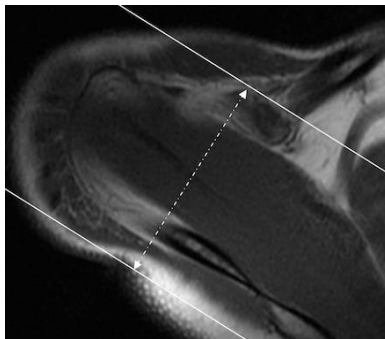

Sagittal from mid-scapula through deltoid

