SPINE

Example =
ACCT# 2001253811

SAG SACRUM



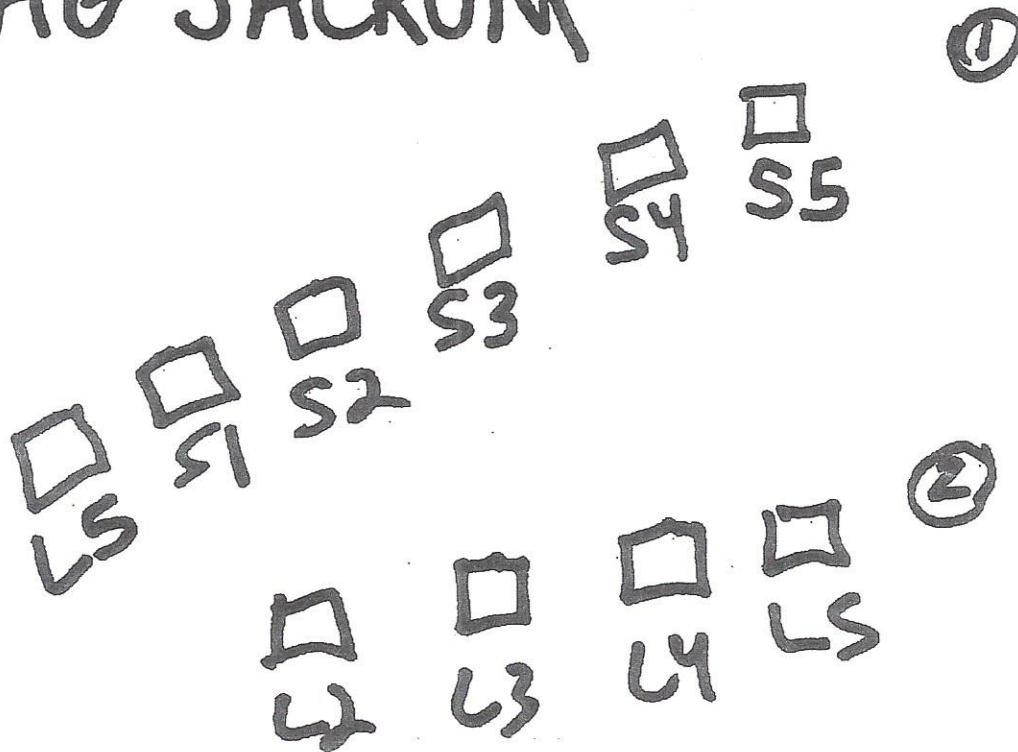

CONUS @ L2

SAG SPINAL CORD



⑤

TRV CONUS (X2)

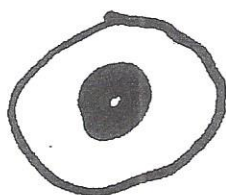

⑥

SAG CAUDA EQUINA (movement)

⑦

TRV CAUDA EQUINA



⑧

TRV CAUDA EQUINA



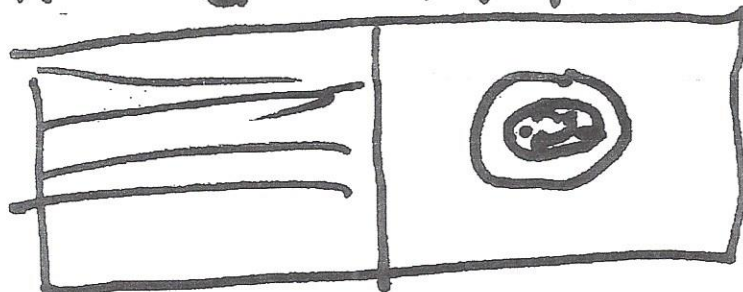

M Mode

⑨

SAG SACRAL DIMPLE

⑩

TRV Sacral Dimple

⑪

Lt Kid Sag & color & Trans

⑫ Rt Kid Sag & color & Trans

Spine

- Conus may be as low as L3 in preterm infants
- normal variant - Filor cyst
- tethered cord (very low conus)
- caudal regression syndrome (blunt ended spinal cord)

YouTube

Ultrasound of the Pediatric
Hip & Spine